The Permanent Arch



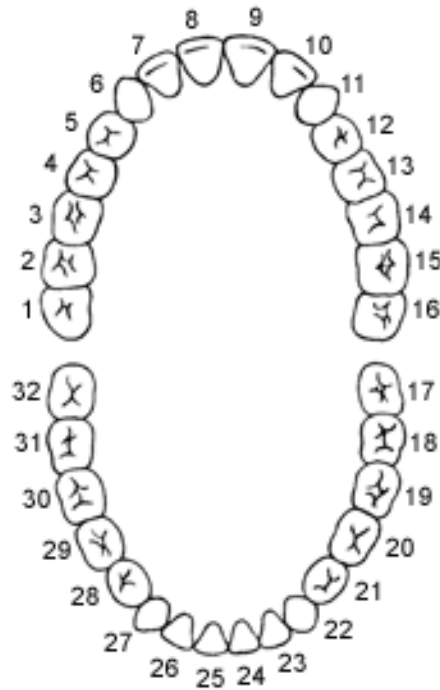

© AMERICAN DENTAL ASSOCIATION. USED WITH PERMISSION

- | | |
|---------------------------------|---------------------------------|
| 1. 3rd Molar (wisdom tooth) | 17. 3rd Molar (wisdom tooth) |
| 2. 2nd Molar (12-yr molar) | 18. 2nd Molar (12-yr molar) |
| 3. 1st Molar (6-yr molar) | 19. 1st Molar (6-yr molar) |
| 4. 2nd Bicuspid (2nd premolar) | 20. 2nd Bicuspid (2nd premolar) |
| 5. 1st Bicuspid (1st premolar) | 21. 1st Bicuspid (1st premolar) |
| 6. Cuspid (canine/eye tooth) | 22. Cuspid (canine/eye tooth) |
| 7. Lateral incisor | 23. Lateral incisor |
| 8. Central incisor | 24. Central incisor |
| 9. Central incisor | 25. Central incisor |
| 10. Lateral incisor | 26. Lateral incisor |
| 11. Cuspid (canine/eye tooth) | 27. Cuspid (canine/eye tooth) |
| 12. 1st Bicuspid (1st premolar) | 28. 1st Bicuspid (1st premolar) |
| 13. 2nd Bicuspid (2nd premolar) | 29. 2nd Bicuspid (2nd premolar) |
| 14. 1st Molar (6-yr molar) | 30. 1st Molar (6-yr molar) |
| 15. 2nd Molar (12-yr molar) | 31. 2nd Molar (12-yr molar) |
| 16. 3rd Molar (wisdom tooth) | 32. 3rd Molar (wisdom tooth) |